Lumbar Vertebra (L2)
lateral view (of 1 and of 2)

- body
- pedicle
- transverse process
- spinous process
- superior articular process
- inferior articular process
- intervertebral foramen
 (between 2)



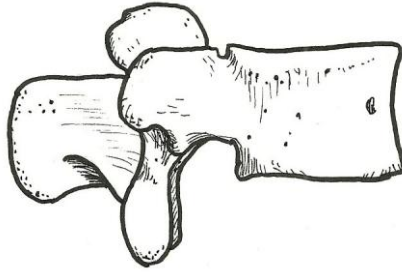

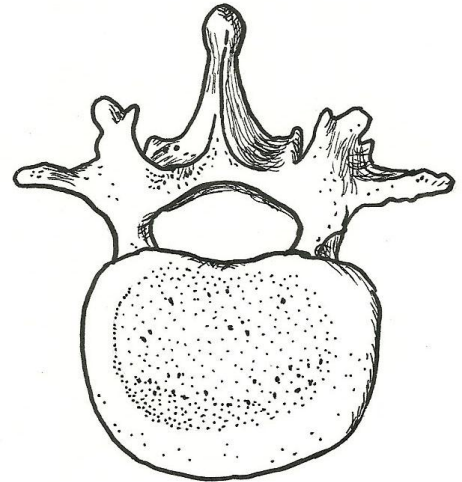

superior view

- body
- pedicle
- lamina
- vertebral foramen
- transverse process
- spinous process
- superior articular process

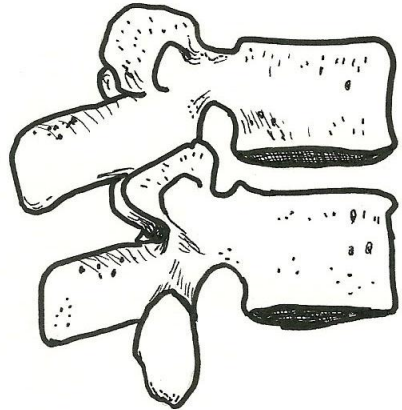

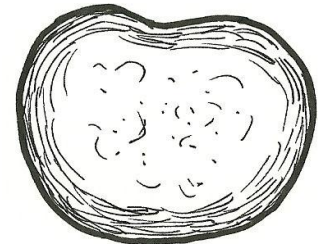

Intervertebral Disc

- intervertebral disc
- annulus fibrosus
- nucleus pulposus

Anterior Sacrum & Coccyx

- sacrum
- coccyx
- anterior sacral foramen



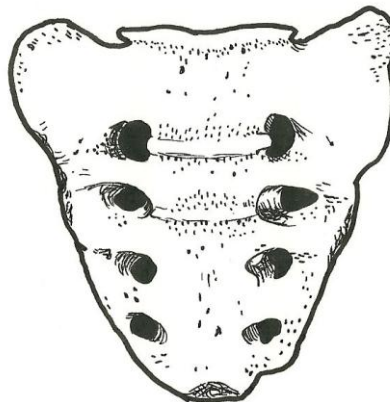

Posterior Sacrum & Coccyx

- sacrum
- coccyx
- posterior sacral foramen

