**Shoulder Girdle – anterior view**

- clavicle
- scapula
  - acromion
  - coracoid process
- humerus
  - head
  - anatomical neck
  - surgical neck
  - greater tubercle
  - lesser tubercle
  - intertubercular sulcus
- acromioclavicular joint
- sternoclavicular joint
- glenohumeral joint



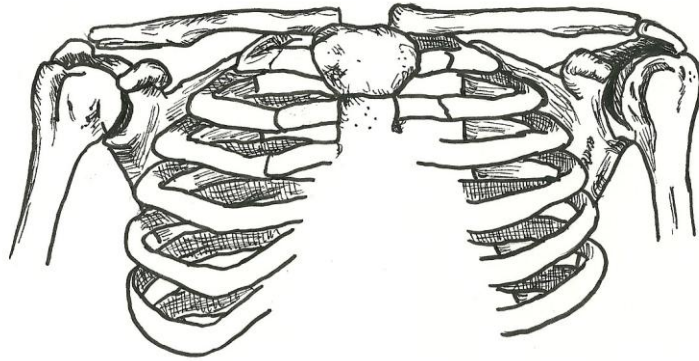

**Scapula – anterior view**

- acromion
- coracoid process
- glenoid cavity
- subscapular fossa



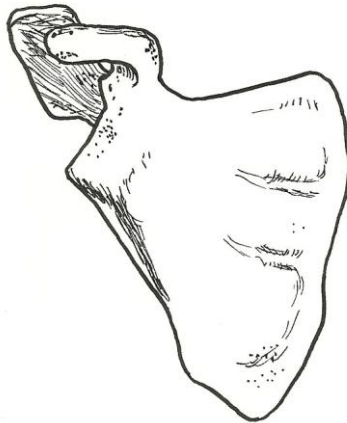

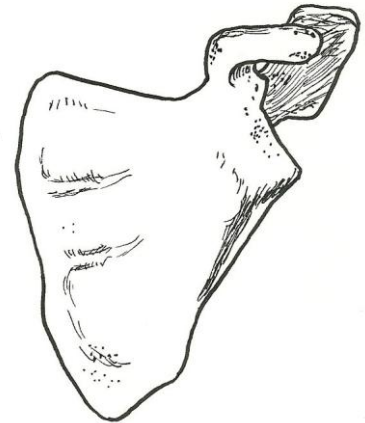

**Scapula – posterior view**

- acromion
- coracoid process
- glenoid cavity
- spine
- supraspinous fossa
- infraspinous fossa



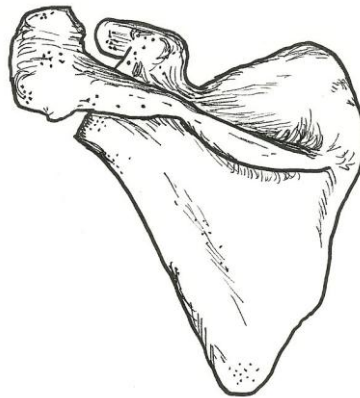

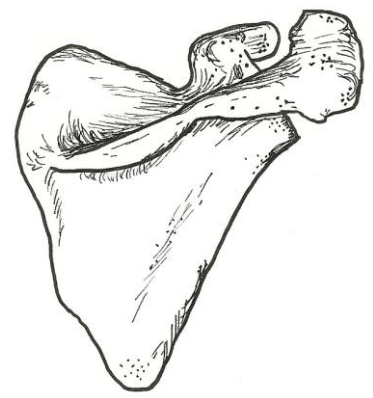

**Scapula – lateral border view**

- acromion
- coracoid process
- glenoid cavity
- spine
- supraspinous fossa
- infraspinous fossa
- subscapular fossa

