**ribcage-anterior view**

- sternum
- manubrium
- body
- xiphoid process
- ribs (1-12)



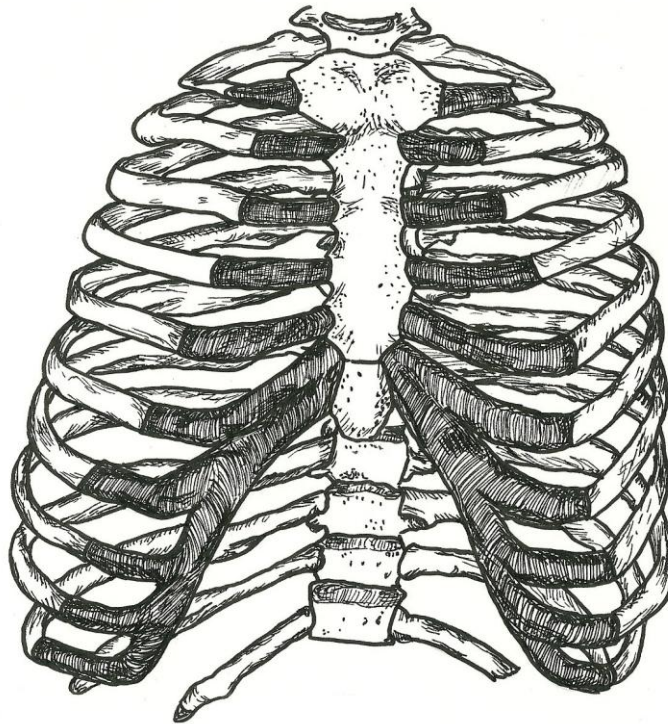

**rib**

- head
- neck
- tubercle
- body



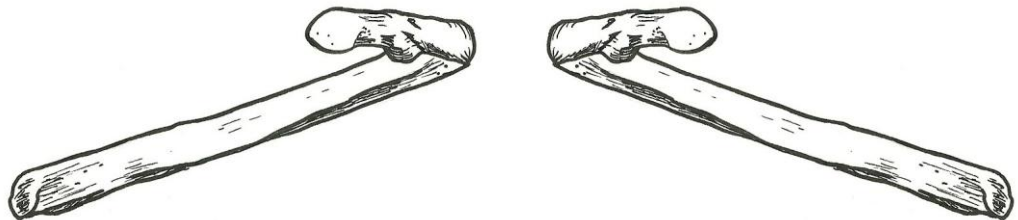

**rib articulating with vertebra**

- head of rib
- body of vertebra
- tubercle of rib
- transverse process of vertebra

