Shoulder Girdle – anterior view

- clavicle
- scapula
 - acromion
 - coracoid process
- humerus
 - head
 - greater tubercle
 - lesser tubercle
 - intertubercular sulcus
- acromioclavicular joint
- sternoclavicular joint
- glenohumeral joint



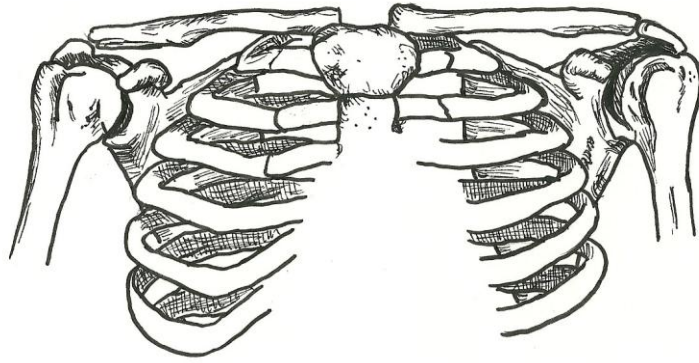

Scapula – anterior view

- acromion
- coracoid process
- glenoid cavity



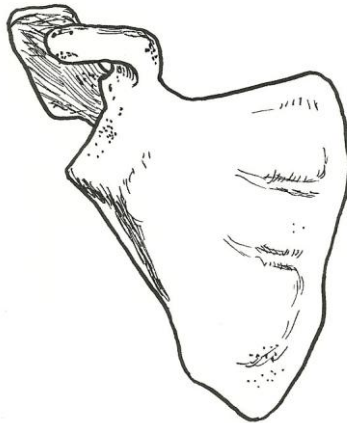

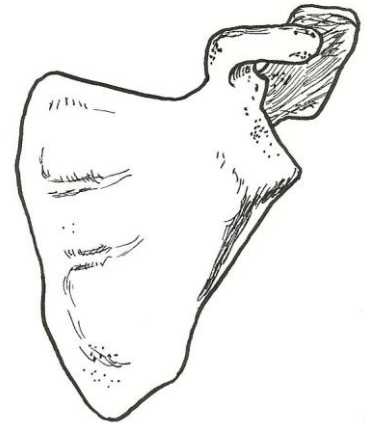

Scapula – posterior view

- acromion
- coracoid process
- glenoid cavity
- spine
- supraspinous fossa



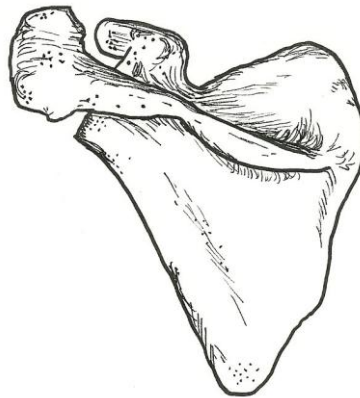

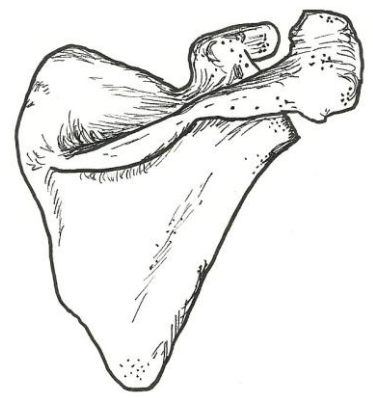

Scapula – lateral border view

- acromion
- coracoid process
- glenoid cavity
- spine
- supraspinous fossa

