Pelvis-superior view

Female & Male

- ischial spine
- iliac crest
- iliac fossa



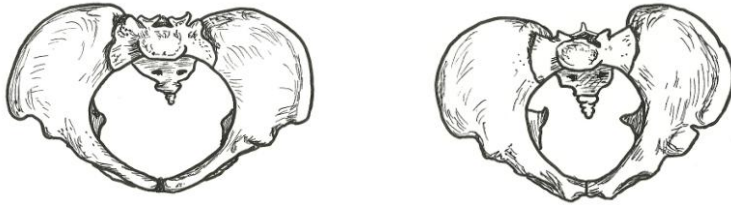

Pelvis – Female

anterior-superior view

- acetabulum
- ilium
- iliac crest
- iliac fossa
- ischial spine
- pubis
- pubic symphysis
- sacrum
- sacroiliac joint
- coxal bone
- true pelvis
- false pelvis

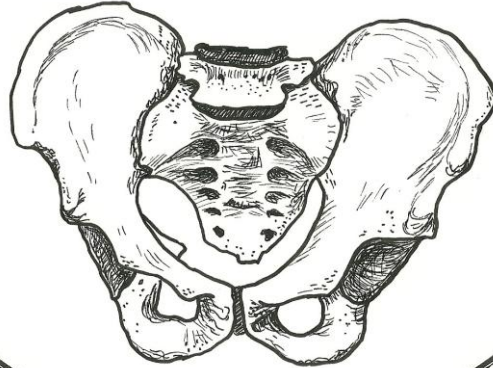

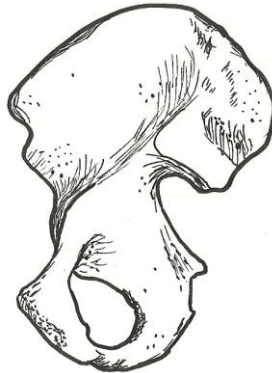

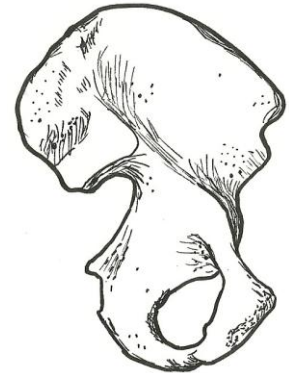

Coxal bone – medial view

- ilium
- iliac crest
- iliac fossa
- ischium
- ischial spine
- pubis

Coxal bone – lateral view

- acetabulum
- ilium
- iliac crest
- ischium
- ischial spine
- ischial tuberosity
- pubis



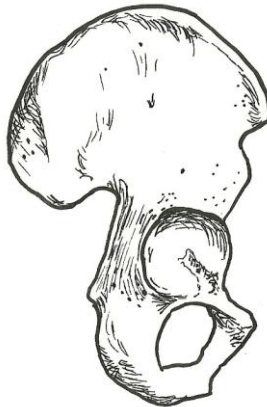

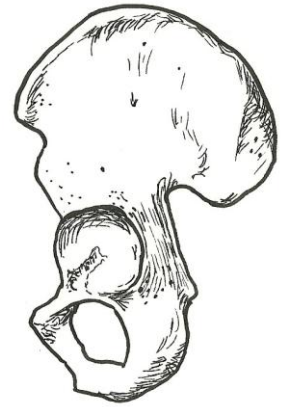

Pelvis – Male

anterior-superior view

- acetabulum
- ilium
- iliac crest
- iliac fossa
- pubis
- pubic symphysis
- sacrum
- sacroiliac joint
- coxal bone

