Foot – superior view

tarsals
 calcaneus
 talus
 navicular
metatarsals
 base
 shaft
 head
phalanges
intertarsal joints
tarsometatarsal joints
metatarsophalangeal joints
interphalangeal joints



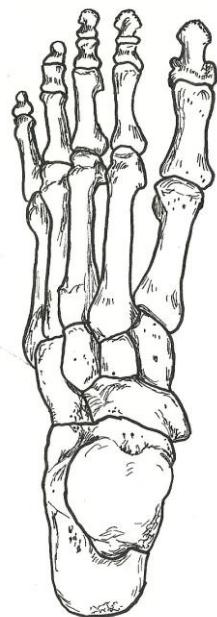

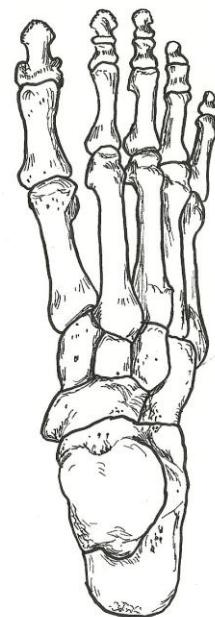

Foot – inferior view

tarsals
 calcaneus
 talus
 navicular
metatarsals
 base
 shaft
 head
phalanges
intertarsal joints
tarsometatarsal joints
metatarsophalangeal joints
interphalangeal joints



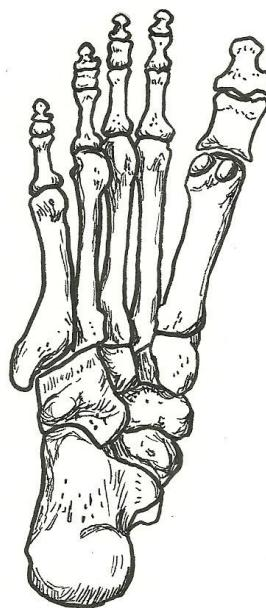

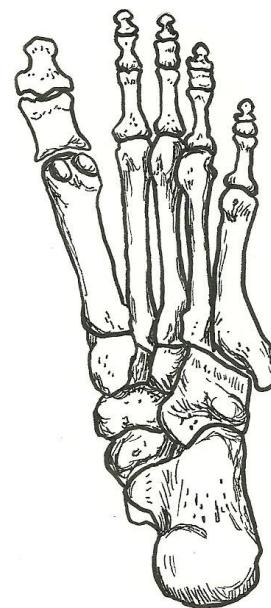

Foot – lateral view

tarsals
 calcaneus
 talus
 navicular
metatarsals
 base
 shaft
 head
phalanges
intertarsal joints
tarsometatarsal joints
metatarsophalangeal joints
interphalangeal joints

