**Lower Limb – anterior view**

- coxal bone
- femur
  - head
  - neck
  - greater trochanter
  - lesser trochanter
- patella
- tibia
  - tibial tuberosity
- fibula
- tibiofemoral joint
- proximal tibiofibular joint
- interosseous membrane
- distal tibiofibular joint
- talocrural joint
- tarsals
- metatarsals
- phalanges



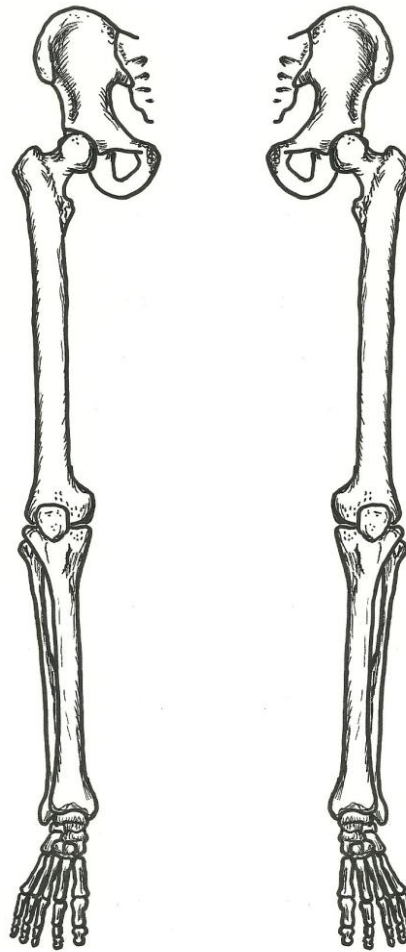

**Lower Limb – lateral view**

- coxal bone
- femur
- patella
- tibia
- fibula
- tarsals
- metatarsals
- phalanges
- tibiofemoral joint

