Upper Limb – anterior view

scapula
humerus
radius
ulna
carpals
metacarpals
phalanges
glenohumeral joint
proximal radioulnar joint
distal radioulnar joint
interosseous membrane



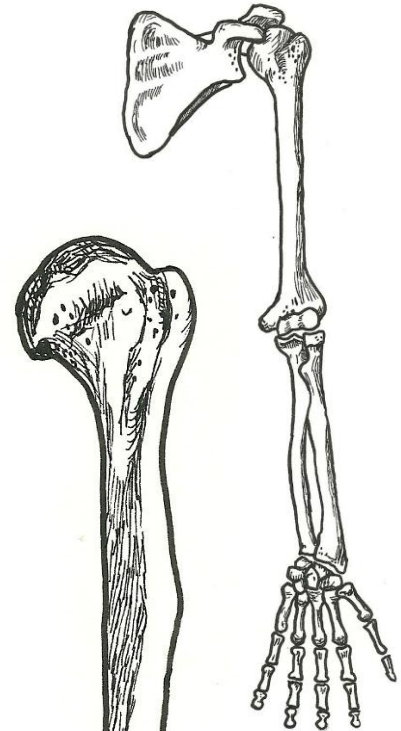

Humerus – anterior view

head
greater tubercle
lesser tubercle
intertubercular sulcus
deltoid tuberosity
lateral epicondyle
medial epicondyle



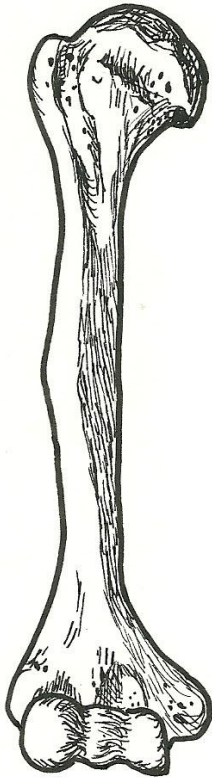

Elbow joint – anterior view

humerus
radius
ulna
head (of radius)
coronoid process
medial epicondyle
lateral epicondyle



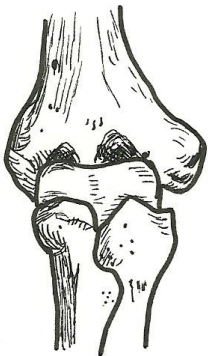

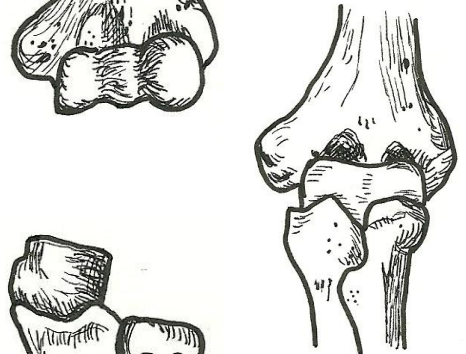

Radius & Ulna – anterior view

radius
head (of radius)
neck
radial tuberosity
styloid process
ulna
coronoid process
olecranon
proximal radioulnar joint
distal radioulnar joint
interosseous membrane



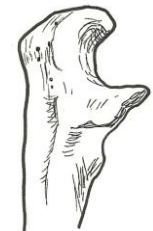

***proximal ulna
(lateral view)***
olecranon
coronoid process