Lower Limb – anterior view

- coxal bone
- femur
 - head
 - neck
 - greater trochanter
 - lesser trochanter
 - lateral epicondyle
 - medial epicondyle
- patella
- tibia
 - tibial tuberosity
 - medial malleolus
- fibula
 - lateral malleolus
- tibiofemoral joint
- proximal tibiofibular joint
- interosseous membrane
- distal tibiofibular joint
- talocrural joint
- tarsals
- metatarsals
- phalanges



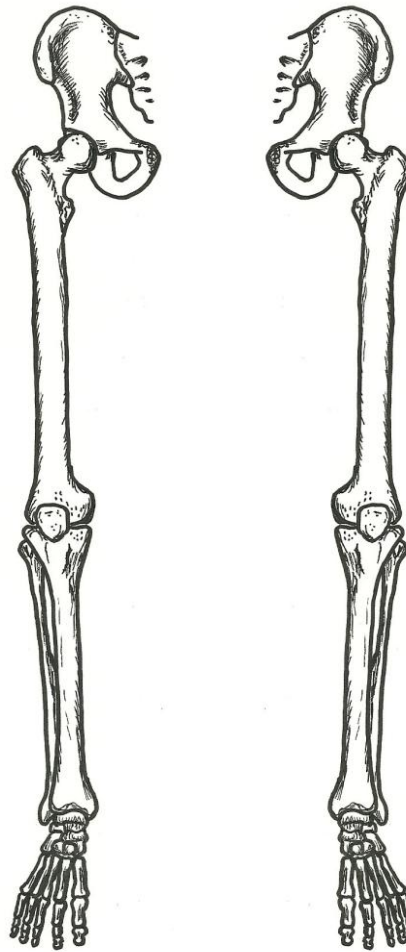

Lower Limb – lateral view

- coxal bone
- femur
- patella
- tibia
- fibula
- tarsals
- metatarsals
- phalanges
- tibiofemoral joint

